Case Report

ISSN: 2379-1039

Use of hemadsorption in pediatric meningococcal sepsis, waterhouse-friderichsen-syndrome, and multiple organ failure

Guido Mandilaras*; Simone Katrin Dold; Robert Dalla Pozza

*Corresponding Author: Guido Mandilaras

Division of Pediatric Cardiology and Pediatric Intensive Care, University Hospital, LMU Munich, 81377 Munich, Germany.

Phone: +49-89-4400-73941; Email: guido.mandilaras@med.uni-munechen.de

Abstract

Community-acquired bacterial meningitis still represents one of the most important infectious diseases worldwide and remains a substantial cause of mortality and morbidity, particularly in both the very young and the elderly patients. The disease is characterized by a hyperinflammatory response with a rapid and excessive production of inflammatory mediators, accompanied by disseminated intravascular coagulation (DIC) and development of Waterhouse–Friderichsen syndrome. Extracorporeal blood purification therapies represent a new therapeutic approach since they seem to be able to attenuate this detrimental process by lowering systemic cytokine levels.

We herein report on an 18-year-old previously healthy male who had to be intubated and mechanically ventilated shortly after hospital admission followed by confirmation of Neisseria meningitidis infection. Antibiotic as well as catecholamine and volume therapy were initiated. Over time he developed excessive hyperinflammation, Waterhouse-Friderichsen-syndrome with purpura fulminans, hyperlactatemia and progressive renal failure, leading to the initiation of combined renal replacement and CytoSorb hemoad-sorption therapy. This resulted in significant decrease in inflammatory parameters and a progressive reduction in catecholamine and lactate levels while peripheral perfusion was restored preventing any loss of extremities. The patient could be extubated 10 days after PICU admission. No adverse or unwanted device-related side effects were documented.

In conclusion, this case report is supporting other promising results in this highly sensitive patient cohort, by showing rapid hemodynamic stabilization and control of hyperinflammation being associated with the use of CytoSorb, however, evidence on the application of the CytoSorb adsorber in pediatrics remain rather sparse and more clinical data are needed.

Keywords

Hemadsorption; Cytokine adsorption; Meningococcal sepsis; CytoSorb; Infection.

Abbreviations

CNS: Central nervous system; PAMPs: Pathogen-associated molecular patterns; DIC: Disseminated intravascular coagulation; CRRT: Continuous renal replacement therapy.

Introduction

Community-acquired bacterial meningitis still represents one of the most important infectious diseases worldwide [1]. Despite advances in antimicrobial therapy and vaccinations, the disease remains a substantial cause of mortality and morbidity, particularly in both the very young and the elderly patients [2]. Predisposing factors for higher susceptibility and poor outcome include age, genetic predispositions, and deficiencies in innate immunity, CNS barrier defects or asplenia [3]. Meningitis is characterized by an acute inflammation of the meninges and subarachnoid space in response to bacterial infection, with the leading causative bacteria being Streptococcus pneumoniae and Neisseria meningitides. Early administration of corticosteroids and empiric antibiotic treatment and therefore eradication of the bacterial pathogen, but also treatment of evolving neurological complications such as elevated intracranial pressure, stroke, and seizures is key for the management of patients with bacterial meningitis. However, once bacteria and pathogen-associated molecular patterns (PAMPs) enter the blood-brain barrier, effects become systemic evoking a hyperinflammatory response accompanied by a rapid and excessive production of cytokines, chemokines, and other inflammatory mediators [4], often culminating in septic shock and multiple organ failure [5]. Disseminated intravascular coagulation (DIC) and development of Waterhouse–Friderichsen syndrome (adrenal gland failure due to acute adrenal hemorrhage) also represent hyperinflammationdriven features of the disease [6]. As the excessive release of inflammatory mediators is critical in the process to go from a localized infection (CNS) to generalized hyperinflammation and septicemia, new therapeutic approaches in the form of extracorporeal blood purification therapies have come into focus. They seem to be able to attenuate this detrimental process by lowering systemic cytokine levels. In this regard, the CytoSorb hemadsorption device intended as adjunctive treatment for patients with elevated cytokine levels in the setting of SIRS, sepsis and septic shock has shown promising results in the field of critical care and cardiac surgery, not only in adults [7-9], but also in some pediatric cases [10]. Moreover, the device has been shown to also bind PAMPs and other inflammatory mediators involved in the process.

We herein report on young patient successfully treated with CytoSorb hemadsorption for meningococcal sepsis, Waterhouse-Fridrichsen-Syndrome, and multiple organ failure.

Case Presentation

An 18-year-old male without relevant medical history presented at the emergency room of a peripheral primary care hospital with nausea and headaches. During the hospital admission process, the patient increasingly developed petechiae over his entire body, resulting in the preliminary diagnosis of meningococcal sepsis. Following initiation of antibacterial therapy with cefotaxime (2 x 4g iv) and Page 2

Vol 8: Issue 12: 1889

ampicillin (3 x 5g iv) as well as administration of dexamethasone (3 x 10 mg iv), the patient had to be intubated due to respiratory insufficiency and a central venous and arterial catheter was inserted. Subsequently, catecholamine (norepinephrine 0.8 mg/h) and volume therapy (2 l isotonic saline, 2000 IE prothrombin complex, 2x fresh frozen plasma, 1x platelet concentrate) were started due to progressing hemodynamic instability. Microbiological analysis of the liquor puncture confirmed presence of Neisseria *Meningitidis type B* bacteria. The mechanically ventilated patient was then transferred under ongoing catecholamine therapy to our pediatric intensive care (PICU) unit for further diagnosis and therapy. At that time, the patient clinically exhibited a picture of full-blown Waterhouse-Fridrichsen-syndrome with purpura fulminans accompanied by ubiquitous petechial hemorrhages and hyperlactatemia (max. 10.8 mmol/l). Hydrocortisone administration was started according to the guidelines (50 mg/m² body surface) paralleled by sedation with midazolam and sufentanyl, which was later complemented by propofol and dexmedetomidin. Antibiotic therapy was supplemented by tobramycin and disseminated intravascular coagulopathy was treated by means of repeated doses of fresh frozen plasma, platelet concentrates, and vitamin K. Echocardiography revealed a restricted cardiac function with an EF of 31% and inotropic therapy was extended by epinephrine and milrinone, accordingly. Mechanical ventilation had to be intensified because of increasing bronchial secretions and left atelectasis (max positive end-expiratory pressure [PEEP] 10 mbar). Due to progressive renal failure with elevated retention parameters, continuous renal replacement therapy (CRRT) was started five hours after PICU admission and approximately twelve hours later a CytoSorb hemoadsorber was additionally added to the circuit to control excessive hyperinflammation (IL-6 >200.000 pg/ml). CytoSorb was used in combination with CRRT (CRRT 12 days in total, 2 CytoSorb cartridges for a total duration of approximately 50 hours) run in hemodiafiltration (CVVHDF) mode at a blood flow rate of average 120 ml/min using heparin anticoagulation. During combined CVVHDF and hemadsorption treatment, a significant decrease in inflammatory parameters was noticed (Figure 1A), pointing towards control of the hyperinflammatory state, while catecholamine (Figure 1B) and lactate levels could also be reduced progressively. The respiratory situation stabilized during treatment and cardiac function started to improve. Additionally, there were no further petechial hemorrhages, and no peripheral ischemia was observed. Continuous hemodiafiltration was switched to intermittent dialysis as renal function consecutively improved as evidenced by a normalization in retention parameters and return of spontaneous diuresis. The pulmonary situation slowly improved with inhalation and repeated bronchoscopy with bronchial lavage, so that the patient could be extubated 10 days after PICU admission. The further follow-up was characterized by mild delirium and development of critical illness neuropathy with pronounced tremors, which, however, resolved during his further stay. Two weeks after admission to the PICU, the patient was transferred to the general pediatric ward in stable clinical condition with a normal cardiac function (EF 70%) and was discharged from the hospital shortly afterwards.

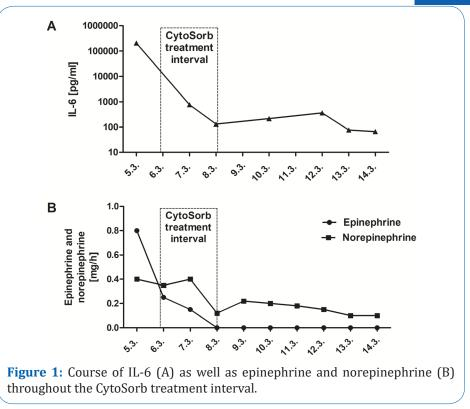

Discussion

This case shows a successful treatment of an 18-year-old patient with meningococcal sepsis, Waterhouse-Friderichsen-Syndrome, and multiple organ failure, using a combination of standard therapy, CVVHDF and CytoSorb hemadsorption. Treatment was associated with a rapid and significant reduction in plasma cytokine levels, accompanied by improved hemodynamics normalization of plasma lactate levels and restored peripheral perfusion preventing any loss of extremities. No adverse or any device-related side effects were documented during or after the treatment sessions and the combination was practical, technically feasible and appeared to be highly beneficial for the patient.

Initially deteriorating hemodynamics were most likely a result of the extreme severity of the disease with pronounced hyperinflammation and disproportionately high cytokine levels. These levels could be significantly reduced over the first 48 hours of the combined therapy (IL-6 from >200,000 to 770 pg/ml), until also a sustained hemodynamic improvement was observed. This early and rapid hemodynamic stabilization of the patient might also have contributed to avoid any amputation of extremities. Overall, these results are in line with a recent case series in five adult patients with pneumo- and meningococcal sepsis, reporting rapid and clear stabilization in hemodynamics along with a reduction in catecholamine dosages, a decrease in lactate as well as a less-than-expected loss of extremities [11]. Additionally, improvements in cardiac function were observed under hemadsorption therapy, which is in line with a recent report on the use of CytoSorb therapy in severe multisystem inflammatory syndrome (MIS-C) [12].

As with every other therapy next to proper patient selection, timing and dosing seem to be crucial aspects also for CytoSorb therapy. Early start within the first 24 hours after diagnosis of a septic/vasoplegic shock state seems to be of utmost importance [11] and therapy should be continued with new adsorbers

until sufficient stabilization of the hemodynamic condition is achieved. Evidence from a recent publication point towards beneficial effects of changing the first 1-2 adsorbers after already 12 hours to ensure maximal removal capacity [13].

Antibacterial treatment is obviously a cornerstone of causative therapy in the field of meningococcal sepsis and potential unwanted drug removal by extracorporeal therapies should always be taken into consideration. The very positive clinical course in our case, however, does not imply that relevant removal of applied antibiotic drugs was present and a recent animal study investigating the impact of CytoSorb hemadsorption on drugs was concluding that the therapy appears to have limited effect on the pharmacokinetics of the majority of drugs tested [14]. Nevertheless, therapeutic drug monitoring is recommended to increase the safety of the procedure.

Conclusion

In conclusion this case report is supporting other promising results in this highly sensitive patient cohort, by showing rapid hemodynamic stabilization and control of hyperinflammation being associated with the use of CytoSorb, however, evidence on the application of the CytoSorb adsorber in pediatrics remain rather sparse and more clinical data are needed.

Declarations

Ethics statement: Written informed consent was obtained from the child's parents for publication of the details of the medical case and any accompanying images. The research was conducted ethically in accordance with the World Medical Association Declaration of Helsinki.

Authors contributions: GM and SKD collected, retrieved, and analyzed data. RDP drafted the manuscript. All authors revised the manuscript for important intellectual content.

Financial support: There was no financial support for this study.

Conflict of interest: None of the authors have any conflicts of interest associated with this report.

The Author(s) state that this manuscript has not been published previously and is not currently being assessed for publication by any other journal. Each Author has contributed substantially to the research, preparation and production of the paper and approves of its submission to the Journal.

References

1. van de Beek D, de Gans J, Tunkel AR, Wijdicks EF. Community-acquired bacterial meningitis in adults. N Engl J Med. 2006; 354: 44-53.

2. Tacon CL, Flower O. Diagnosis and management of bacterial meningitis in the paediatric population: a review. Emerg Med Int. 2012; 2012: 320309.

3. Brouwer MC, Tunkel AR, van de Beek D. Epidemiology, diagnosis, and antimicrobial treatment of acute bacterial meningitis. Clin Microbiol Rev. 2010; 23: 467-92.

4. Coutinho LG, Grandgirard D, Leib SL, Agnez-Lima LF. Cerebrospinal-fluid cytokine and chemokine profile in patients with pneumococcal and meningococcal meningitis. BMC Infect Dis. 2013; 13: 326.

5. Muralidharan R, Mateen FJ, Rabinstein AA. Outcome of fulminant bacterial meningitis in adult patients. Eur J Neurol. 2014; 21: 447-53.

6. Van De Beek D, Spanjaard L, Vermeulen M, De Gans J, Weisfelt M, Reitsma JB, Clinical Features and Prognostic Factors in Adults with Bacterial Meningitis. N Engl J Med. 2004; 351: 1849–1859

7. Kogelmann K, Jarczak D, Scheller M, Drüner M. Hemoadsorption by CytoSorb in septic patients: a case series. Crit Care. 2017; 21: 74.

8. Träger K, Skrabal C, Fischer G, Datzmann T, Schroeder J, Fritzler D, Hartmann J, Liebold A, Reinelt H. Hemoadsorption treatment of patients with acute infective endocarditis during surgery with cardiopulmonary bypass - a case series. Int J Artif Organs. 2017; 40: 240-249.

9. Friesecke S, Stecher SS, Gross S, Felix SB, Nierhaus A. Extracorporeal cytokine elimination as rescue therapy in refractory septic shock: a prospective single-center study. Journal Artif Organs. 2017; 20: 252-259

10. Bottari G, Guzzo I, Marano M, Stoppa F, Ravà L, et al. Hemoperfusion with Cytosorb in pediatric patients with septic shock: A retrospective observational study. Int J Artif Organs. 2020; 43: 587-593.

11. Leonardis F, De Angelis V, Frisardi F, Pietrafitta C, Riva I, Martino Valetti T, Broletti V, Marchesi G, Menato L, Nani R, Marson F, Fabbris M, Cabrini L, Colombo S, Zangrillo A, Coniglio C, Stalteri L, Giuliani G, Dalmastri V, Gordini G, La Manna G. Effect of hemoadsorption for cytokine removal in pneumococcal and meningococcal sepsis. Case Reports in Critical Care. 2018; 1205613.

12. Bottari G, Confalone V, Cotugno N, Guzzo I, Perdichizzi S, et al. Efficacy of CytoSorb in a Pediatric Case of Severe Multisystem Infammatory Syndrome (MIS-C): A Clinical Case Report. Front Pediatr. 2021; 9: 676298.

13. Berlot G, Samola V, Barbaresco I, Tomasini A, di Maso V, Bianco F, et al. Effects of the timing and intensity of treatment on septic shock patients treated with CytoSorb®: Clinical experience. Int J Artif Organs. 2022; 45: 249-253.

14. Schneider AG, André P, Scheier J, Schmidt M, Ziervogel H, Buclin T, et al. Pharmacokinetics of anti-infective agents during CytoSorb hemoadsorption. Sci Rep. 2021; 11: 10493.

Manuscript Information: Received: July 17, 2022; Accepted: August 12, 2022; Published: August 19, 2022

Authors Information: Guido Mandilaras*; Simone Katrin Dold; Robert Dalla Pozza Division of Pediatric Cardiology and Pediatric Intensive Care, University Hospital of Munich, LMU, Germany.

Citation: Mandilaras G, Dold SK, Pozza RD. Use of hemadsorption in pediatric meningococcal sepsis, waterhouse-friderichsensyndrome, and multiple organ failure. Open J Clin Med Case Rep. 2022; 1889.

Copy right statement: Content published in the journal follows Creative Commons Attribution License (http://creativecommons.org/licenses/by/4.0). © **Mandilaras G (2022)**

About the Journal: Open Journal of Clinical and Medical Case Reports is an international, open access, peer reviewed Journal focusing exclusively on case reports covering all areas of clinical & medical sciences.

Visit the journal website at www.jclinmedcasereports.com

For reprints and other information, contact info@jclinmedcasereports.com