

Clinical Image ISSN: 2379-1039

## Subungual glomic tumor: Clinical image

Angela Rosales-Sotomayor\*; Judith Domínguez-Cherit; Fernanda Gálvez-Alvarez

## \*Corresponding Author: Angela Rosales-Sotomayor

Department of Dermatology Instituto Nacional de Ciencias Médicas y Nutrición Salvador Zubiran, Mexico City, Mexico.

Email: znasw\_2125@hotmail.com

## **Description**

A 49-year-old with a past history of breast and thyroid cancer, presented to the dermatology clinic with a two years history of a nail distrophy and pain on her left thumb fingernail, especially when pressed with a sharp object. On physical and dermoscopic examination, increased Lovibond angle (Figures 1A and 1B), proximal erythronychia, distal onycholysis and subungual hyperkeratosis were observed (Figure 1C).

The patient underwent exploration of the nail bed, intraoperative dermoscopy showed a well-defined tumor with superficial arborizing vessels (Figure 1D). Histological examination showed glomus cells with oval nuclei surrounding the blood vessels in a uniform sheet-like pattern. Glomus tumors are smooth muscle hamartomas arising from glomus bodies on the nail bed or matrix, patients often present for pain and inespecific finding resulting in diagnostic delays. Differential diagnosis includes mixoid cyst, pyogenic granuloma, superficial acral fibromyxoma, squamous cell carcinoma, acquired digital fibrokeratoma and other subungual nail tumors. On follow-up she had no deformity of the nail plate.

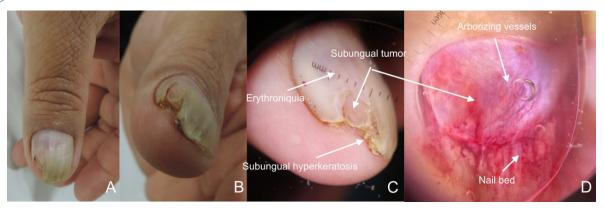

Figure 1

Manuscript Information: Received: June 22, 2022; Accepted: July 22, 2022; Published: July 29, 2022

**Authors Information:** Angela Rosales Sotomayor; Judith Dominguez Cherit; Fernanda Gálvez Alvarez\* Department of Dermatology, Instituto Nacional de Ciencias Médicas y Nutrición Salvador Zubirán, Mexico City, Mexico.

**Citation:** Rosales-Sotomayor A, Domínguez-Cherit J, Gálvez-Alvarez F. Subungual glomic tumor: Clinical image. Open J Clin Med Case Rep. 2022; 1880.

**Copy right statement:** Content published in the journal follows Creative Commons Attribution License (http://creativecommons.org/licenses/by/4.0). © **Rosales-Sotomayor (2022)** 

**About the Journal:** Open Journal of Clinical and Medical Case Reports is an international, open access, peer reviewed Journal focusing exclusively on case reports covering all areas of clinical & medical sciences.

Visit the journal website at www.jclinmedcasereports.com

For reprints and other information, contact info@jclinmedcasereports.com