

ISSN: 2379-1039

# Clinical emergency of acute aortic dissection

William Zuccon; Anna Kostihova; Erika Taravelli; Alessia Morello; Giuseppe Lupi; Alberto Gigliotti; Giovanni Viganò

### \*Corresponding Author: Zuccon William

Emergency Unit, Major Hospital, Crema, Italy.

Email: wzuccon@libero.it

#### Abstract

In this work, the Authors report a particular case of extensive Type A thoraco-abdominal aortic dissection. This pathology, even in the presence of a completely silent cardiological history, can occur suddenly and dramatically, affecting high mortality. Aortic dissection usually has an acute onset that clinically can range from chest pain to cardiac shock. Type A dissection can involve the ascending thoracic aorta and the aortic arch or can extend to the entire aorta and, due to the high risk of rupture, this pathology is an indication for life-saving cardiac surgery in emergency. Therefore, timely diagnosis and the subsequent dedicated therapeutic process of life-saving cardiac surgery allow to improve the prognosis of these patients by reducing their morbidity and mortality.

# **Keywords**

aortic dissection Type A.

# **Background**

Acute aortic dissection is the most frequent pathology of all aortic pathologies and is burdened by high perioperative mortality. Type A dissection involves the ascending thoracic aorta and the aortic arch and can be limited to them, but more often it can extend to the entire aorta. This pathology often occurs suddenly and dramatically, in fact affecting the high mortality.

As in our case reported, during the care of a patient with acute onset of chest pain and signs of cardiocirculatory shock, the initial clinical evaluation and the echocardiogram performed in the emergency room allows you to quickly orient the diagnosis towards this type of pathology so that, with intensive care for hemodynamic compensation, by activating of the thoraco-abdominal staging AngioCT, the subsequent phases of treatment of the critically ill can be planned in the shortest possible time. Due to the high risk of rupture, and the consequent very high mortality, this pathology is an indication for life-saving cardiac surgery in emergency [1].

### **Clinical Case**

Patient D.U., a 53-year-old man, with a positive history of arterial hypertension on drug therapy and, 10 years earlier, a previous cerebral aneurysmectomy due an aneurysm of the right sylvian artery. The patient comes to our emergency unit for sudden and short-lasting chest pain followed by presyncope with marked bradycardia and hypotension. Cardiac ultrasound performed in the emergency room showed dilation of the aortic bulb and ascending aorta, with a double track visible up to the aortic arch, together with severe aortic valve insufficiency (Figure 1,2). The subsequent thoraco-abdominal AngioTac showed the presence of Type A aortic dissection extended from the aortic root up to the left common iliac artery (Figures 3,4,5), the dissection extends cranially along the epiaortic vessels dissecting the trunk right brachycephalic. Complete blood tests were normal except for the D-dimer value above 20 mcg/ml. The ECG demonstrated sinus bradycardia with ventricular repolarization within the limits. Rapid antigenic Ag-RDTs and molecular SARS CoV - 2 tests were negative. On the basis of the tomographic data, the patient was subsequently transferred by competence to the specialist cardiac surgery unit.

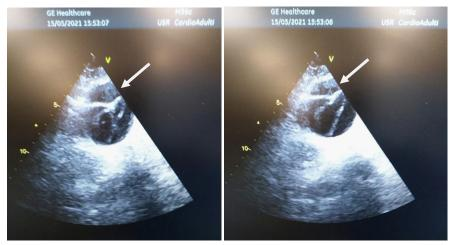

Figure 1&2: Echocardiography: aortic bulb dilation - Ascending aorta with double track appearance.

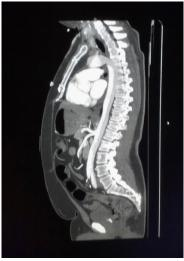

Figure 3: Thoraco-abdominal AngioTac: dissection from the aortic root to the left common iliac artery.

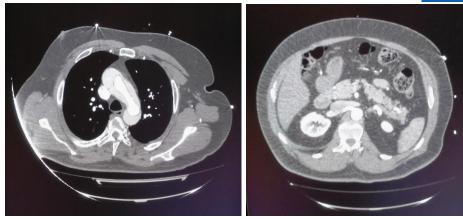

Figure 3&4: Thoraco-abdominal AngioCT scan: 2 significant images of thoracic and abdominal dissection

### **Discussion**

As can be seen from the international literature, acute aortic dissection is the most frequent pathology among aortic pathologies and is burdened by a high perioperative mortality, with mortality rates of 1-2% per hour after the onset of symptoms in untreated patients. The risk of death depends on the extent of the dissection and is highest in dissections of the ascending aorta [1].

In general, dissection may involve the ascending aorta, the aortic arch, the descending and abdominal aorta, or the entire aorta, and usually occurs at a 'breach' or tear in the intimal artery wall through which the column of high pressure blood makes its way, causing the detachment of the layers of the aortic vessel wall, with the formation of two lumens, true and false, communicating through an entrance hole and separated by an intimal flap [2].

Causes of acute aortic dissection include arteriosclerosis, arterial hypertension, aneurysms and inflammation of the aorta, acquired valvulopathies, congenital/hereditary anomalies such as collagenopathies (Marfan, Ehler-Danlos or Loeys-Dietz syndromes), inflammatory forms (Takayasu arteritis or Erythematosus Systemic Lupus), trauma (direct, penetrating wounds or severe decelerations), infectious causes (from bacterial and fungal infections), as well as pregnancy and pleasure habits (smoking or cocaine abuse) [3].

Clinically, acute aortic dissection begin with acute chest pain, such as a stab, which may be anterior or infrascapular; the pain can also be migratory and associated with very serious clinical signs such as loss of consciousness and cardiocirculatory shock [4]. In emergency, the key exams for these patients are the transthoracic echocardiogram, which allows us to evaluate above all the state of the aortic valve and the aortic root, and the thoraco-abdominal AngioCT for the purpose of adequate staging [5].

Regarding the surgical and anatomical subdivision, aortic dissection is most commonly classified according to Stanford by Type A proximal and Type B distal. Type A proximal dissection involves the ascending thoracic aorta and the aortic arch and can be limited to them, but more often it can extend to the entire aorta; due to the high risk of rupture, and the consequent very high mortality, this pathology is an indication for life-saving cardiac open surgery in emergency. Type B distal dissection, on the other hand, originates from the descending thoracic aorta and, in this case, if there is no risk of organ malperfusion, suffering of the abdominal viscera or spinal cord, or imminent risk of rupture, it is treated with medical

therapy, where pain and systemic pressure can be controlled with drugs; if endovascular treatment is indicated, this is made possible thanks to the important cooperation with the interventional radiologists in the structured operating room, including angiography [6]. Finally, surgical and perioperative procedures will vary depending on the presentation and aortic pathology [7].

### **Conclusion**

Our case illustrates a case of Type A acute aortic dissection involving the entire length of the aorta. No other pathology such as acute aorta dissection, even in the presence of a completely silent cardiological history, can occur suddenly and dramatically with a wide spectrum of vascular lesions.

During the care of a patient with acute onset of chest pain and signs of cardiocirculatory shock, the initial clinical evaluation and the echocardiogram performed in the emergency room allow to orient towards a diagnosis of aortic dissection, in order to activate in the shortest possible time the subsequent execution of thoraco-abdominal AngioCT. In fact, timely diagnosis with next dedicated therapeutic process for a live-saving intent, allow to improve the prognosis of these patients and reduce morbidity and mortality.

#### **Declarations**

**Copyrights:** The Authors transfer ownership of the copyright to your journal in the event their work will be published in the same Journal. They declare that the article is original, it has not been sent for publication to another journals and has not already been published. They also state that the research reported in their work has been carried out in compliance with the Helsinky Declaration and the principles governing animal research.

**Authors' Contribution:** ZW: Planned work, conducted the literature search and produced the report. TE: Reviewed literature and produced the report. AG: Helped in contributed to produce the report. ZW and VG: Final revision before delivery. All authors have reviewed the final report and approve its publication.

**Conflict of interest:** This work has no financial support by the creator or other sources. None of the authors have any conflicts of interest to disclose.

**Ethical considerations:** Support for this work has been entirely provided by institutional and/or departmental sources. Partecipant data will be provided after approval by the Related Author and the Health Management of the Major Hospital, Crema.

### References

- 1. Yuanjia Zhu, Bharathi Lingala, Michael Baiocchi, Jacqueline J. Tao, Veronica Toro Arana, Jason W. Khoo, Kiah M. Williams, Abd Al-Rahman Traboulsi, Hilary C. Hammond, Anson M. Lee, William Hiesinger, Jack Boyd, Philip E. Oyer, Edward B. Stinson, Bruce A. Reitz, R. Scott Mitchell, Craig Miller, Michael P. Fischbein, Y. Joseph Woo. Type A Aortic Dissection. Experience Over 5 Decades. Journal of the American College of Cardiology 2020; Vol 76 Nr 14.
- 2. Liliana Reis, Inês Almeida, Rogério Teixeira, Andreia Fernandes, José Nascimento, Lino Gonçalves. Suprasternal echocardiography and aortic dissection. Rev Port Cardiol. 2017; 36: 151-152.
- 3. Joanna Gawinecka, Felix Schönrath, Arnold von Eckardstein. Acute aortic dissection: pathogenesis, risk factors and diagnosis. Swiss Med Wkly. 2017; 25: 147.
- 4. Ana F Resende, Francisca Saraiva, Rui Cerqueira, Adelino F Leite-Moreira, Filipe Macedo. Surgical treatment of type A acute aortic syndrome: a single-center 10-year experience. Rev Port Cir Cardiotorac Vasc. 2016; 23: 29-36.

- 5. Volovárová R, Volovár Š, Lhotský J, Baxa J, Matějovič M. Aortic dissection and other acute aortic syndromes in the emergency department. Vnitr Lek 2019; 65: 506-514.
- 6. Tomas Gudbjartsson, Anders Ahlsson, Arnar Geirsson, Jarmo Gunn, Vibeke Hjortdal, Anders Jeppsson, Ari Mennander, Igor Zindovic, Christian Olsson. Acute type A aortic dissection a review. Scandinavian Cardiovascular Journal 2020; 54 Nr 1.
- 7. Elsayed RS, Cohen RG, Fleischman F, Bowdish ME. Acute Type A Aortic Dissection. Cardiol Clin 2017; 35: 331-345.

Manuscript Information: Received: May 25, 2021; Accepted: October 05, 2021; Published: October 29, 2021

**Authors Information:** William Zuccon¹; Anna Kostihova¹; Erika Taravelli²; Alessia Morello¹; Giuseppe Lupi³; Alberto Gigliotti³; Giovanni Viganò¹

<sup>1</sup>Emergency Unit, Major Hospital, Crema, Italy.

<sup>2</sup>Cardiologic Unit, Major Hospital, Crema, Italy.

<sup>3</sup>Intensive Care Unit, Major Hospital, Crema, Italy.

**Citation:** Zuccon W, Kostihova A, Taravelli E, Morello A, Lupi G, Gigliotti A, Viganò G. Clinical emergency of acute aortic dissection. Open J Clin Med Case Rep. 2021; 1798.

**Copy right statement:** Content published in the journal follows Creative Commons Attribution License (http://creativecommons.org/licenses/by/4.0). © **Zuccon W (2021)** 

**About the Journal:** Open Journal of Clinical and Medical Case Reports is an international, open access, peer reviewed Journal focusing exclusively on case reports covering all areas of clinical & medical sciences.

Visit the journal website at www.jclinmedcasereports.com

For reprints and other information, contact info@jclinmedcasereports.com