

Clinical Image ISSN: 2379-1039

## Occlusion of the bilio pancreatic limb post OAGB

Rany Aoun\*; Serge Kassar; Ghassan Chakhtoura

## \*Corresponding Author: Rany Aoun

Department of Digestive Surgery, Hotel Dieu de France Hospital, University Saint Joseph Medical School, Beirut, Lebanon.

Phone: +96171635615; Email: ranyaoun@gmail.com

## **Clinical Image Description**

A 29-year-old female presented with a severe acute epigastric pain that started two days ago and it was unbearable even with all over the counter pain killers. She underwent a laparoscopic cholecystectomy and one anastomosis gastric bypass (OAGB) for morbid obesity and gallbladder stones. The patient was stable without icterus. Clinical examination showed epigastric pain on palpation and blood tests were normal. CT Scan with intravenous contrast showed a dilated duodenum and biliary tract. The laparoscopic approach showed an occlusion of the bilio pancreatic limb through a bride between the left lobe of the liver and the remnant stomach. The patient benefits from a laparoscopic section of this one single adhesion and she was discharged on day 1.

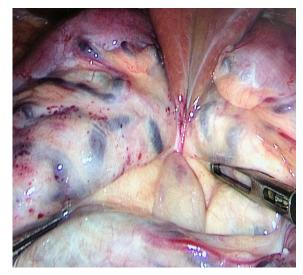

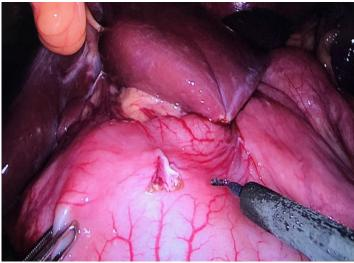

Manuscript Information: Received: July 18, 2021; Accepted: August 24, 2021; Published: August 31, 2021

Authors Information: Rany Aoun\*; Serge Kassar; Ghassan Chakhtoura

Department of Digestive Surgery, Hotel Dieu de France Hospital, University Saint Joseph Medical School, Beirut, Lebanon.

**Citation:** Aoun R, Kassar S, Chakhtoura G. Occlusion of the bilio pancreatic limb post OAGB. Open J Clin Med Case Rep. 2021; 1785.

**Copy right statement:** Content published in the journal follows Creative Commons Attribution License (http://creativecommons.org/licenses/by/4.0). © **Aoun R (2021)** 

**About the Journal:** Open Journal of Clinical and Medical Case Reports is an international, open access, peer reviewed Journal focusing exclusively on case reports covering all areas of clinical & medical sciences.

Visit the journal website at www.jclinmedcasereports.com

For reprints and other information, contact info@jclinmedcasereports.com