Clinical Image

ISSN: 2379-1039

An uncommon case of Hamman's syndrome

*Anna Favia

Section of Diagnostic Imaging, Interdisciplinary Department of Medicine, "Aldo Moro" University of Bari, Polyclinic of Bari, Piazza G. Cesare 11, Bari, Italy

Phone: +39-340-3596-957; Email: annafavia@libero.it

Clinical Image Description

A 15-year-old boy presented to the Accident and Emergency department for the sudden onset of chest pain and dyspnoea at rest. No pathology in anamnesis. He has denied smoking, trauma, strains, coughing and vomiting. A chest X-ray was performed: it documented the presence of pneumomediastinum, in addition to subcutaneous emphysema in corrispondence of the supraclavicular regions and the right lateral thoracic wall with a diagnosis of Hamman's syndrome. The patient was subjected to chest CT that confirmed the findings highlighted on the X-ray, with no evidence of pulmonary blebs or pneumothorax. The patient was then hospitalized; bronchoscopy and esophagogastroduodenoscopy turned out negative. No invasive treatment has been undertaken, with complete resolution of the clinical anomalies in 10 days. Hamman'syndrome is a rare but possible entity, especially in young patients, even in the absence of risk factors.

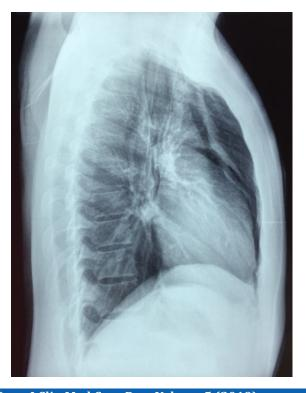

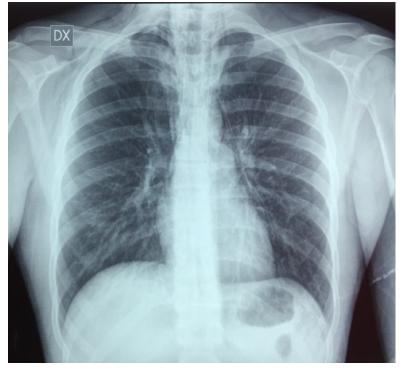

Open J Clin Med Case Rep: Volume 5 (2019)

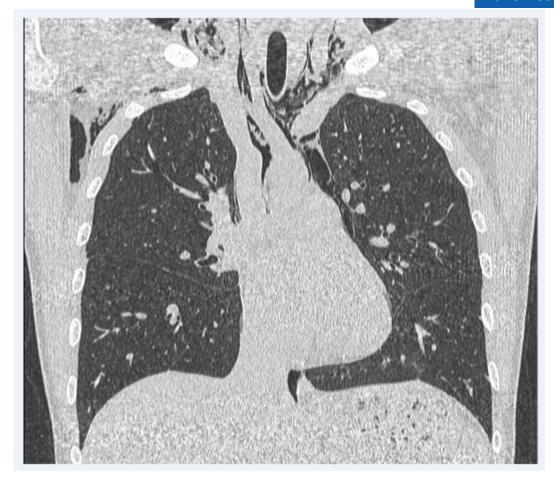

Manuscript Information: Received: July 31, 2019; Accepted: October 09, 2019; Published: October 15, 2019

Authors Information: Anna Favia

Section of Diagnostic Imaging, Interdisciplinary Department of Medicine, "Aldo Moro" University of Bari, Polyclinic of Bari, Piazza G. Cesare 11, Bari, Italy

Citation: Favia A. An uncommon case of hamman's syndrome. Open J Clin Med Case Rep. 2019; 1592.

Copy right statement: Content published in the journal follows Creative Commons Attribution License (http://creativecommons.org/licenses/by/4.0). © **Favia A 2019**

About the Journal: Open Journal of Clinical and Medical Case Reports is an international, open access, peer reviewed Journal focusing exclusively on case reports covering all areas of clinical & medical sciences.

Visit the journal website at www.jclinmedcasereports.com

For reprints and other information, contact info@jclinmedcasereports.com