Open Journal of Clinical & Medical Case Reports

Clinical Image

Volume 4 (2018) Issue 24

ISSN 2379-1039

Right-lower quadrant abdominal pain in Emergency Department

Yale Tung Chen*; Rosario Torres Santos-Olmo

*Yale Tung Chen

Department of Emergency Medicine, University Hospital of La Paz, Madrid, Spain. Email: yale.tung@salud.madrid.org

Description

A 50-year-old man, with past history of hypertension and ischemic heart disease, presented to the Emergency Department (ED) with sudden right-lower quadrant abdominal pain and nausea, which began 24 hours before. He had a blood pressure of 108/68 mmHg, heart rate 105 bpm, and axillary temperature $38.3 \,^{\circ}$ C. Physical exam showed rebound tenderness on McBurney point. Laboratory workup was only remarkable for WBC 16.900/µL [3.700-11.600], CRP 75.3mg/dL [0.0-3.0]. Abdominal CT (Panel A) after normal ultrasound showed a linear image in the edematous terminal ileum (Blue arrow), with surrounding fat inflammation. He was taken to the operating room with the finding of ileum perforation and peritonitis due to chicken bone. He was discharged after 7 days of intravenous antibiotics.

This case emphasizes that in the ED rare causes (zebras) for common clinical presentation happens(as any foreign body tends to lodge in the ileocecal junction), and merits consideration.

Figures

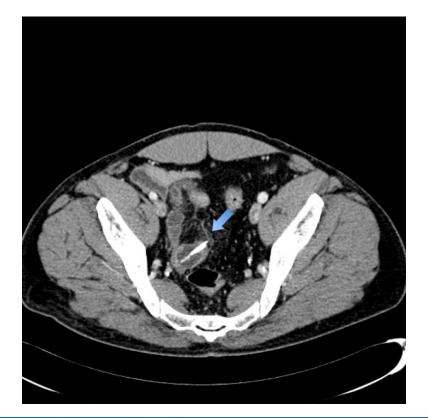

Manuscript Information: Received: September 24, 2018; Accepted: December 21, 2018; Published: December 31, 2018

Authors Information: Yale Tung Chen*; Rosario Torres Santos-Olmo

Department of Emergency Medicine, University Hospital of La Paz, Madrid, Spain.

Citation: Yale TC, Rosario T. Right-lower quadrant abdominal pain in Emergency Department. Open J Clin Med Case Rep. 2018; 1500.

Copy right statement: Content published in the journal follows Creative Commons Attribution License (http://creativecommons.org/licenses/by/4.0). © **Yale TC 2018**

Journal: Open Journal of Clinical and Medical Case Reports is an international, open access, peer reviewed Journal focusing exclusively on case reports covering all areas of clinical & medical sciences.

Visit the journal website at **www.jclinmedcasereports.com** For reprints and other information, contact editorial office at **info@jclinmedcasereports.com**

Open J Clin Med Case Rep: Volume 4 (2018)