ISSN 2379-1039

A Case of Twin Tubal Pregnancy

Andrea Natale, MD; Allegra Barbasetti, MD^{*}; Michele Vignali, MD

*Andrea Natale, MD

Department of Gynaecology, University of Milan, Italy Email: dott.natale@email.it

Clinical Images

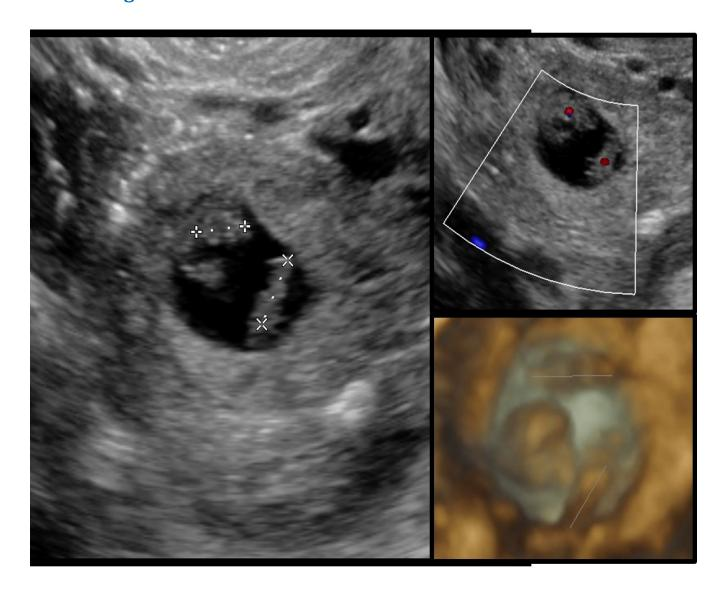

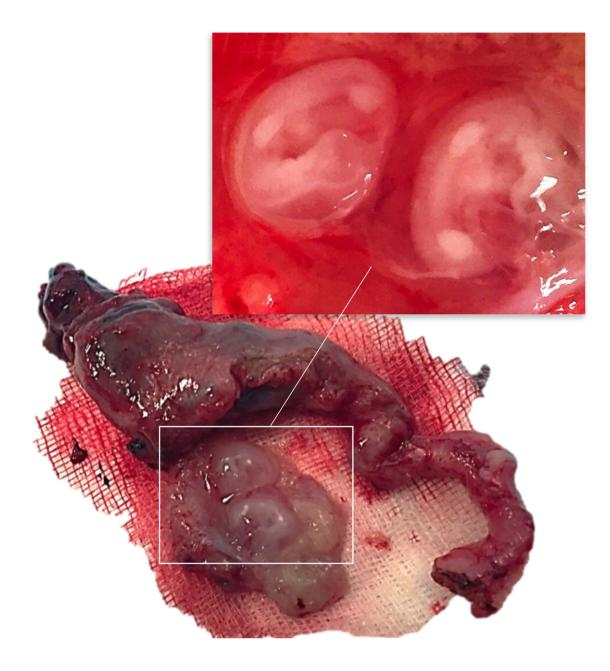

Description

Twin tubal pregnancy is a very rare event with an incidence of 1 in 20000 spontaneous pregnancies (1). Few cases have been published in literature.

This image describes a twin tubal pregnancy in a 22 year old woman, gravida 1. She was referred to our emergency department for vomiting and diarrhoea. Physical examination revealed stable vital signs and a soft abdomen, and vaginal examination revealed a nontender pelvis and vaginal spotting. Last menstrual period date was uncertain. Haemoglobin level was 8,2 g/dl, and human chorionic gonadotropin serum level was 32782 IU/L. During the transvaginal scan a uterine vacuity was observed and a gestational sac in the right salpinx with a twin monochorionic pregnancy at 6 weeks of gestation was detected. Cardiac activity was present for the two embryos (Figure 1). Ultrasound examination found profuse free fluid in the pelvis. The patient underwent an urgent laparoscopy which revealed a ruptured tube bleeding in the pelvis with a gestational sac partially ejected from the breech (Figure 2). A right salpingectomy was performed and the postoperative course was uneventful.

References

1. Goswami D., Nidhi A., Vrinda A. Twin tubal pregnancy: a large unruptured ectopic pregnancy. The Journal of Obstetrics and Gynaecology Research. Vol 41 N. 11: 1820 - 1822, November 2015.

Manuscript Information: Received: July 09, 2016; Accepted: September 02, 2016; Published: September 05, 2016

Authors Information: Andrea Natale, MD^{*}; Allegra Barbasetti, MD; Michele Vignali, MD Department of Gynaecology, University of Milan

Citation: Natale A, Barbasetti A, Vignali M. A case of twin tubal pregnancy. Open J Clin Med Case Rep. 2016; 1158

Copy right statement: Content published in the journal follows Creative Commons Attribution License (http://creativecommons.org/licenses/by/4.0). © **Natale A 2016**

Journal: Open Journal of Clinical and Medical Case Reports is an international, open access, peer reviewed Journal focusing exclusively on case reports covering all areas of clinical & medical sciences.

Visit the journal website at www.jclinmedcasereports.com